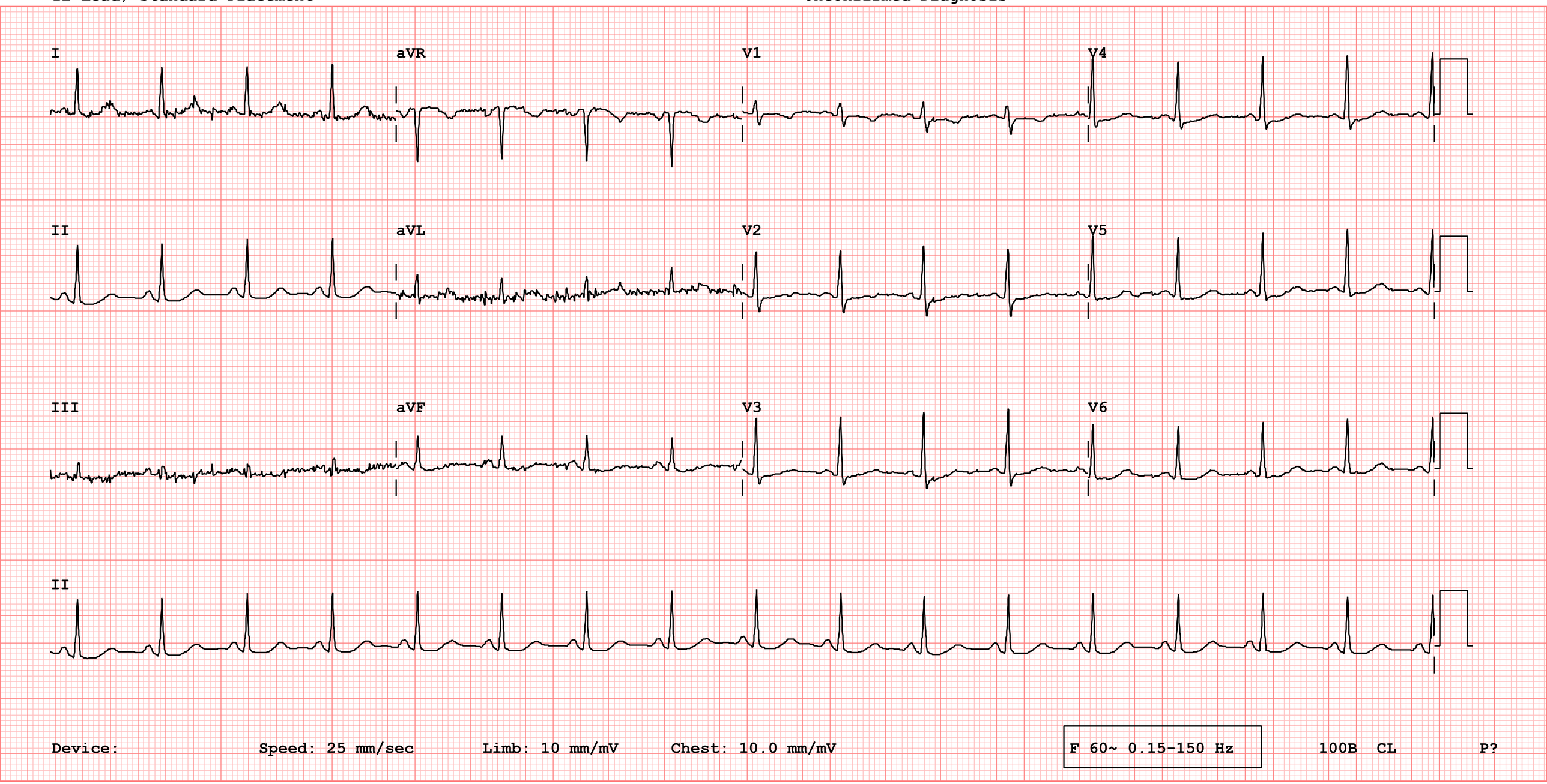
BASVARAJU UMARANI 17/09/2024 15:21:39

44 Years Female SRINIVASA HEART CENTRE,HNK,WGL.

Rate	98	. SINUS RHYTHM	normal P axis, V-rate 50- 99
RR	612	. BORDERLINE SHORT PR INTERVAL	PR int <120mS
PR	117	. ABNORMAL R-WAVE PROGRESSION, EARLY TRANSITION	QRS area>0 in V2
QRSD	62		
QT	338		
QTcB	432		
QTcF	398		
--AXIS--			
P	59		
QRS	41	- OTHERWISE NORMAL ECG -	
T	20		

12 Lead; Standard Placement Unconfirmed Diagnosis



Device: Speed: 25 mm/sec Limb: 10 mm/mV Chest: 10.0 mm/mV F 60~ 0.15-150 Hz 100B CL P?